Patient 1:



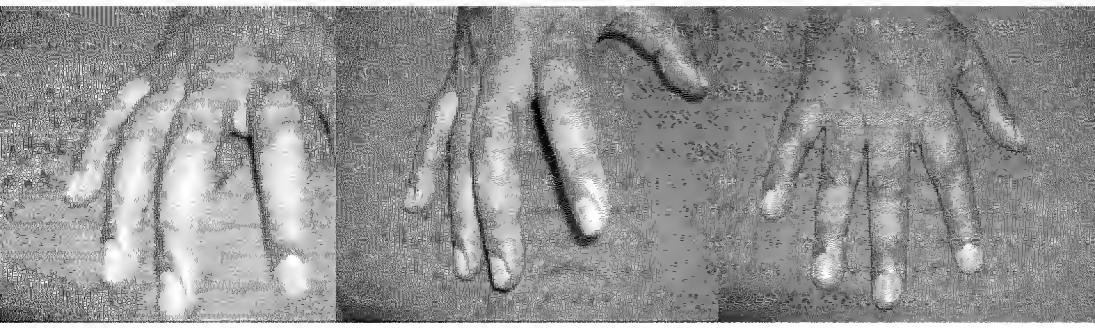

Initial

Visit 1

Visit 2

Patient 2:

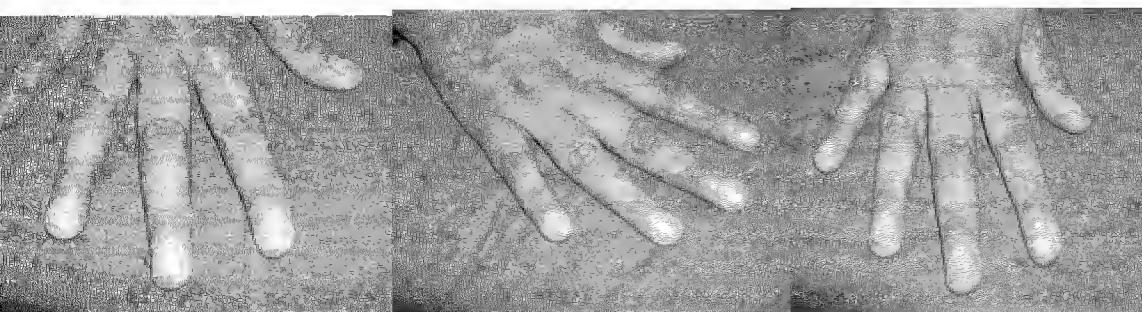

Initial

Visit 1

Visit 2

Patient 3



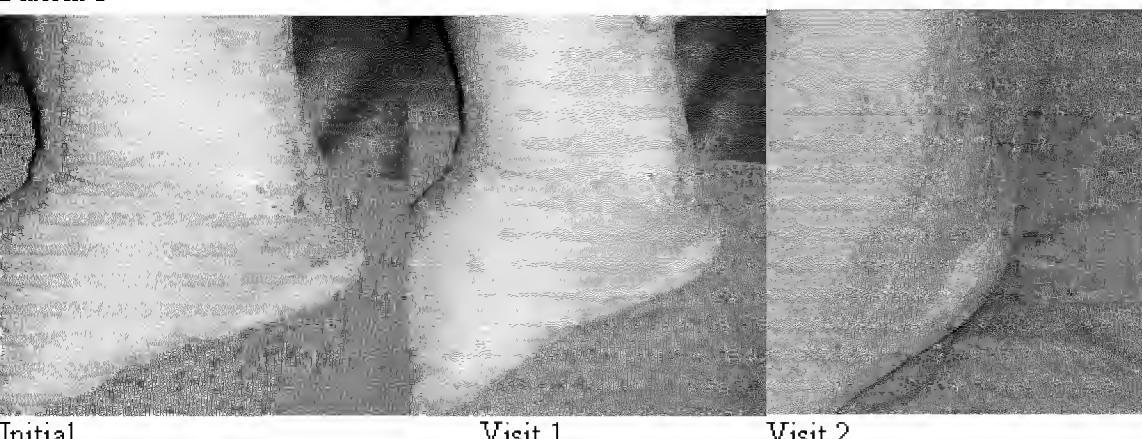

Initial

Visit 1

Visit 2

Figure 1: Improvement in psoriasis lesions –Patient 1, Patient 2, Patient 3.

Photographs show initial lesion and lesion appearance at 4 week intervals

Patient 4



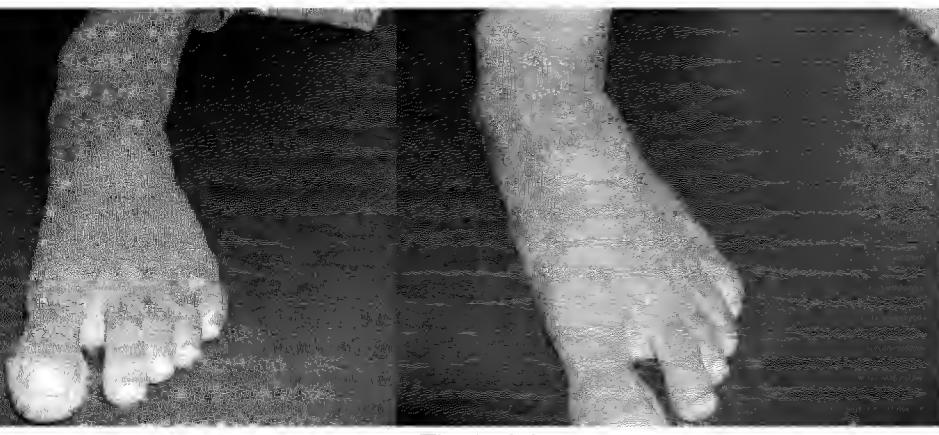

Initial

Final visit

Patient 5

Initial

Visit 1

Visit 2

Patient 6



Initial

Visit 2

Figure 2: Improvement in psoriasis lesions –Patient 4, Patient 5, Patient 6.

Photographs show initial lesion and lesion appearance at 4 week intervals

Patient 7



Initial

Visit 2

Patient 8



Initial

Visit 2

Patient 9



Initial

Visit 2

Figure 3: Improvement in psoriasis lesions –Patient 7, Patient 8, Patient 9.

Photographs show initial lesion and lesion appearance at 4 week intervals

Patient 10



Patient 11



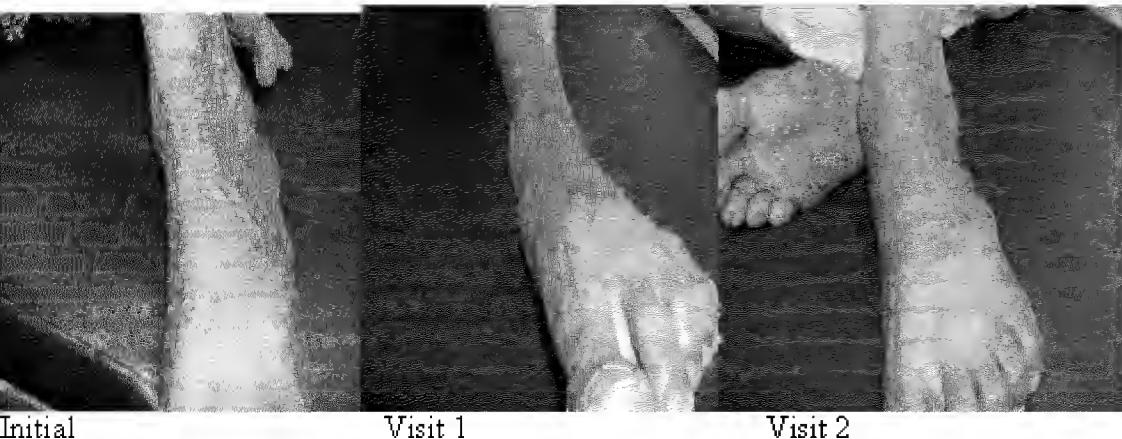

Initial

Visit 1

Visit 2

Patient 12



Initial

Visit 1

Visit 2

Figure 4: Improvement in psoriasis lesions –Patient 10, Patient 11, Patient 12.

Photographs show initial lesion and lesion appearance at 4 week intervals